COURBES DE RÉFÉRENCE

Dr Reda LAMZIBRI

BIPARIETAL



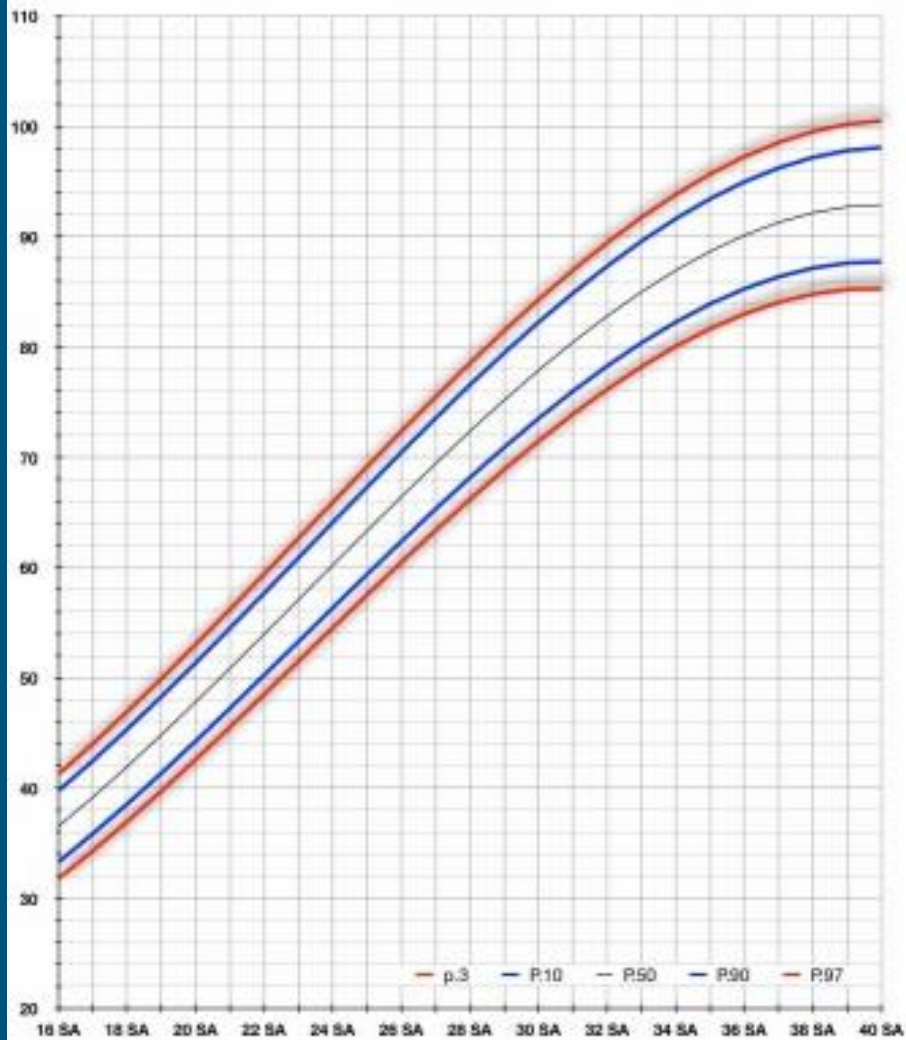

ESTIMATION ÉCHOGRAPHIQUE DU POIDS FŒTAL



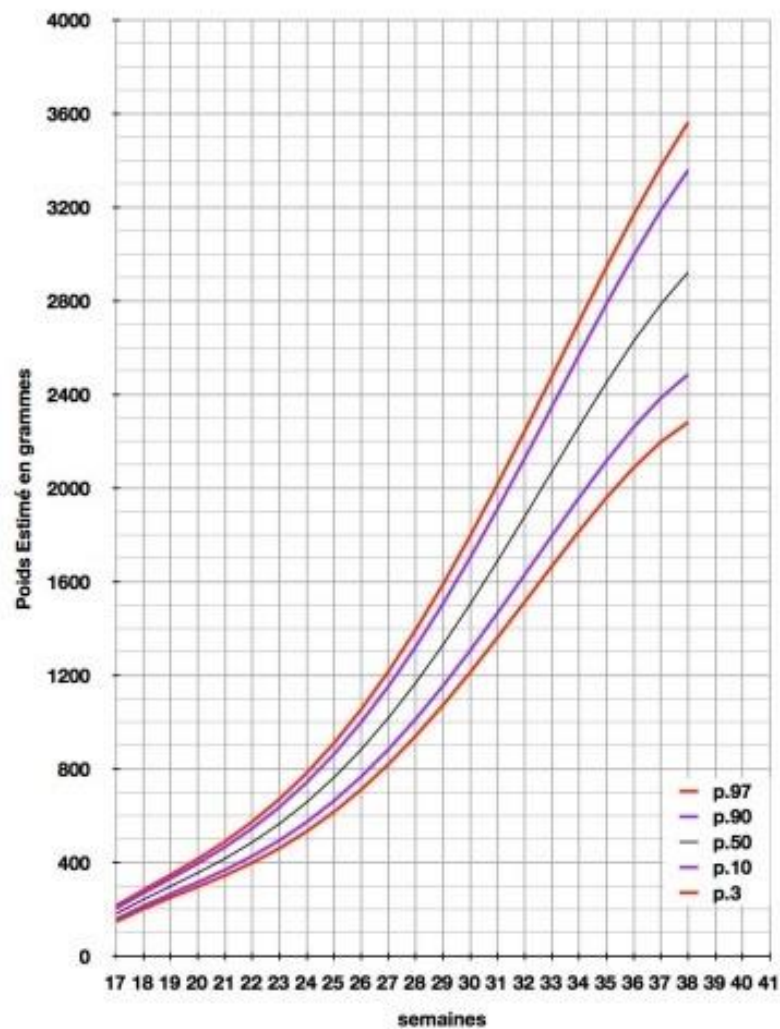

Clarté nucale d'après Snijders, Nicolaides (nuchal translucency)



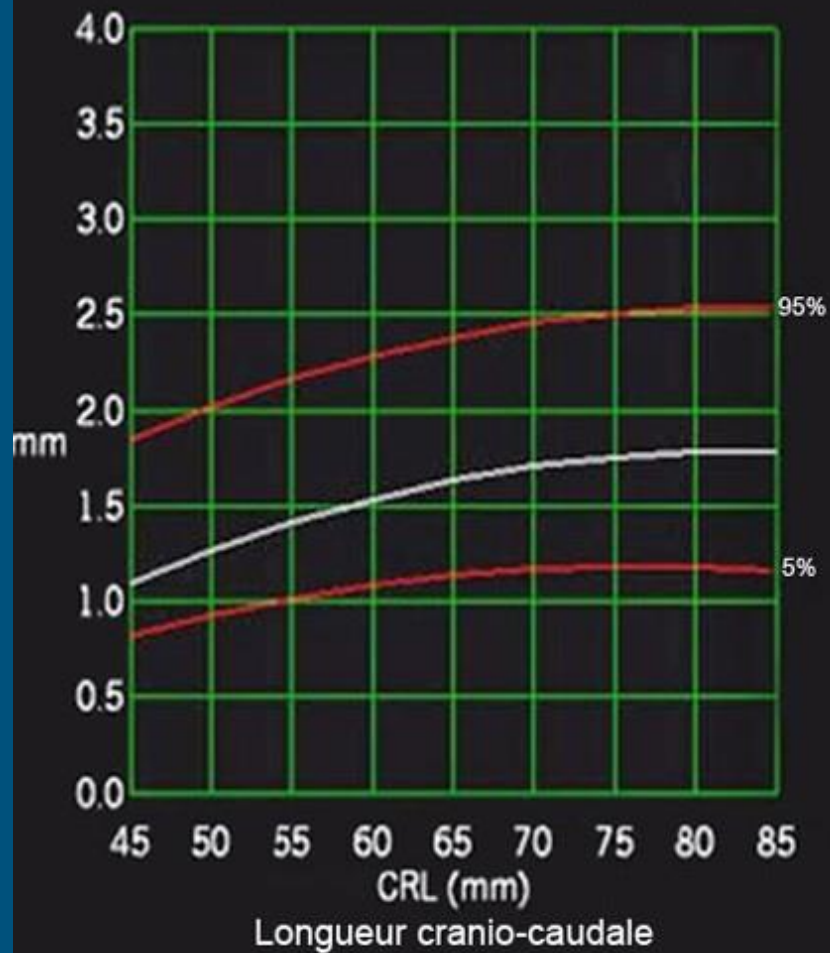

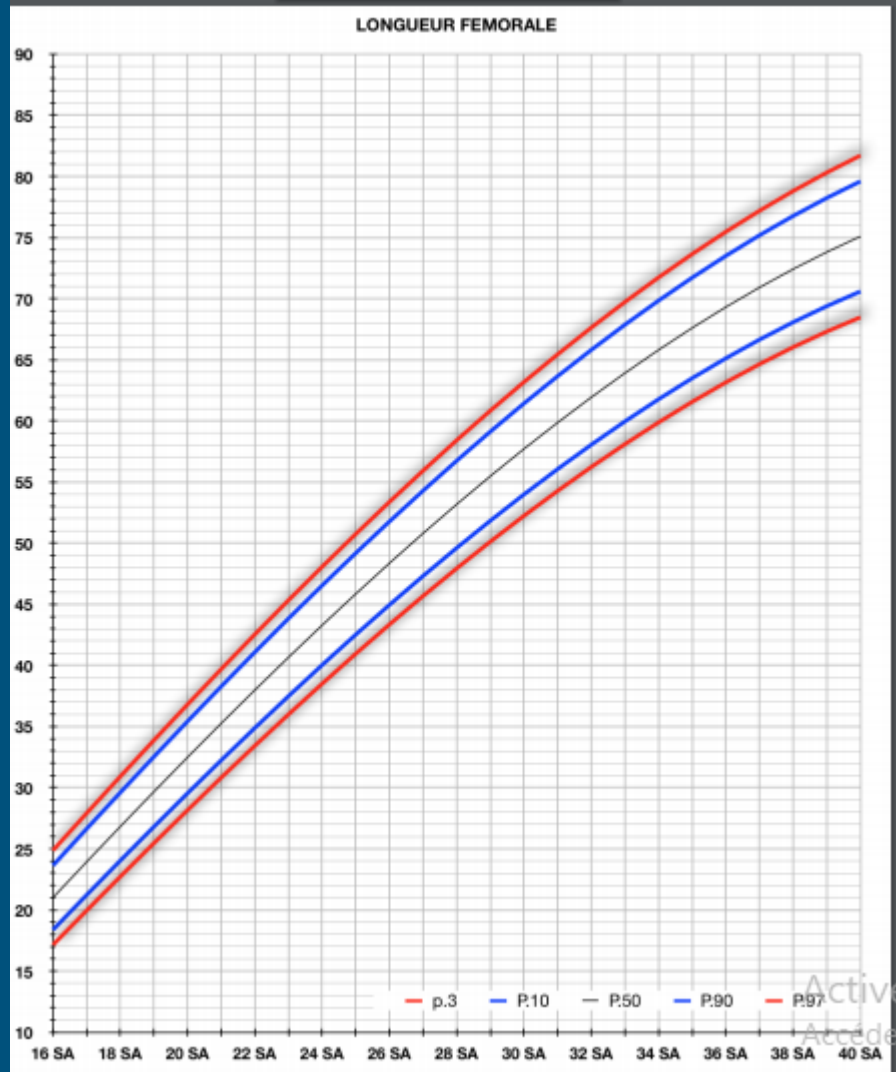

PERIMETRE ABDOMINAL



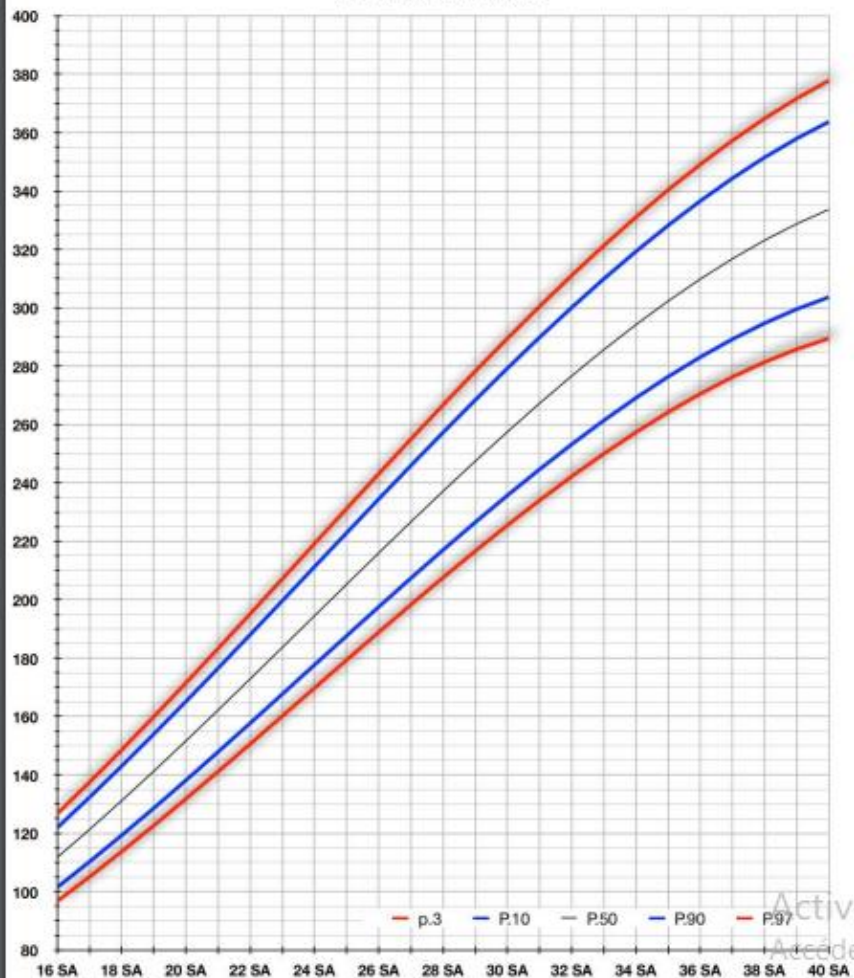

L. J. Salomon, M. Deyne, J. Crépeau, G. Broday, C. Talbot, N. Fries, M. Althuser
CPEF - Collège Français d'Échographie Fœtale - Ultrasound Obstet Gynecol 2006; 28: 193-198

PERIMETRE CEPHALIQUE

